

**Orthopedic Foundation for Animals**  
**Preliminary Hip Dysplasia Evaluation Report**



A Not-for-Profit  
Organization

**MORTY**  
*registered name*

**NOREG2451468**  
*registration no.*

**HYBRID**  
*breed*

**M**  
*sex*

*film/test/lab #*

**12/23/2021**  
*date of birth*

**985141005783441**  
*tattoo/microchip/DNA profile*

**15**  
*age at evaluation in months*

**2451468**  
*application number*

**04/24/2023**  
*date of report*

**Owner**

**JENNY SCRIBNER**  
1697 N 320 W  
OREM UT 84057

**Veterinarian**

**SOUTH MOUNTAIN PET CARE**  
132 E 13800 S  
DRAPER UT 84020

Preliminary Hip Dysplasia Evaluation Report

\_\_\_\_\_ **EXCELLENT HIP JOINT CONFORMATION**

superior hip joint conformation as compared with other individuals of the same breed and age

\_\_\_\_\_ **BORDERLINE HIP JOINT CONFORMATION**

marginal hip joint conformation of indeterminate status with respect to hip dysplasia at this time -- Repeat study in six months

✓

\_\_\_\_\_ **GOOD HIP JOINT CONFORMATION**

well formed hip joint conformation as compared with other individuals of the same breed and age

\_\_\_\_\_ **MILD HIP DYSPLASIA**

radiographic evidence of minor dysplastic changes of the hip joints

\_\_\_\_\_ **FAIR HIP JOINT CONFORMATION**

minor irregularities of the hip joint conformation as compared with other individuals of the same breed and age

\_\_\_\_\_ **MODERATE HIP DYSPLASIA**

well defined radiographic evidence of dysplastic changes of the hip joints

\_\_\_\_\_ **SEVERE HIP DYSPLASIA**

radiographic evidence of marked dysplastic changes of the hip joints

**RADIOGRAPHIC FINDINGS**

- \_\_\_\_\_ subluxation  
\_\_\_\_\_ remodeling of femoral head/neck  
\_\_\_\_\_ osteoarthritis/degenerative joint disease  
\_\_\_\_\_ shallow acetabula  
\_\_\_\_\_ acetabular rim/edge change

- \_\_\_\_\_ unilateral pathology \_\_\_\_\_ left \_\_\_\_\_ right  
\_\_\_\_\_ transitional vertebra  
\_\_\_\_\_ spondylosis  
\_\_\_\_\_ panosteitis

G.G. KELLER, DVM, MS, DACVR  
CHIEF OF VETERINARY SERVICES

**ORTHOPEDIC FOUNDATION FOR ANIMALS, INC.**

**MORTY**  
*registered name*

**HYBRID**  
*breed*

*film/test/lab #*

**985141005783441**  
*tattoo/microchip/DNA profile*

**2451468**  
*application number*

**04/21/2023**  
*date of report*

**RESULTS:**

The results of the examination submitted to OFA indicate that no evidence of patellar luxation was recognized.

**owner**

**JENNY SCRIBNER**  
1697 N 320 W  
OREM UT 84057

OFA eCert



Verify QR scan

**NOREG2451468**  
*registration no.*

**M**  
*sex*

**12/23/2021**  
*date of birth*

**15**  
*age at evaluation in months*



A Not-For-Profit Organization

**HY-PA8238/15M/P-VPI**  
*O.F.A. NUMBER*

*This number issued with the right to correct or revoke by the Orthopedic Foundation for Animals.*

**NORMAL - PRACTITIONER**

**G.G.KELLER, D.V.M., M.S., DACVR**  
CHIEF OF VETERINARY SERVICES

[www.ofa.org](http://www.ofa.org)

This electronic OFA certificate was generated on: 04/21/2023

This certification can be verified on the OFA website by entering the dog's registration number into the orange search box located at the top of the page or by scanning the QR code above.

If there are any errors on this certificate, please email [CORRECTIONS@OFFA.ORG](mailto:CORRECTIONS@OFFA.ORG) to request a correction.

Orthopedic Foundation for Animals, Inc.  
2300 E. Nifong Blvd.  
Columbia, MO 65201-3806

OFA website: [www.ofa.org](http://www.ofa.org)  
E-mail address: [ofa@offa.org](mailto:ofa@offa.org)  
Phone number: 573-442-0418  
Fax number: 573-875-5073

**ORTHOPEDIC FOUNDATION FOR ANIMALS, INC.**

**MORTY**  
registered name

**HYBRID**  
breed

film/test/lab #

**985141005783441**  
tattoo/microchip/DNA profile

**2451468**  
application number

**04/21/2023**  
date of report

**RESULTS:**

Normal cardiovascular examination via auscultation - No evidence of congenital or acquired heart disease was noted. Since acquired heart disease may develop later, these evaluation results remain valid for one year, and annual examinations are recommended to continue to monitor cardiac health.

**NOREG2451468**  
registration no.

**M**  
sex

**12/23/2021**  
date of birth

**15**  
age at evaluation in months



A Not-For-Profit Organization



**HY-BCA4445/15M/P-VPI**  
O.F.A. NUMBER

*This number issued with the right to correct or revoke by the Orthopedic Foundation for Animals.*

**NORMAL/CLEAR - PRACTITIONER**

owner  
**JENNY SCRIBNER**  
1697 N 320 W  
OREM UT 84057



**G.G.KELLER. D.V.M., M.S., DACVR**  
CHIEF OF VETERINARY SERVICES

**www.ofa.org**

This electronic OFA certificate was generated on: 04/21/2023

This certification can be verified on the OFA website by entering the dog's registration number into the orange search box located at the top of the page or by scanning the QR code above.

If there are any errors on this certificate, please email [CORRECTIONS@OFFA.ORG](mailto:CORRECTIONS@OFFA.ORG) to request a correction.

Orthopedic Foundation for Animals, Inc.  
2300 E. Nifong Blvd.  
Columbia, MO 65201-3806

OFA website: [www.ofa.org](http://www.ofa.org)  
E-mail address: [ofa@offa.org](mailto:ofa@offa.org)  
Phone number: 573-442-0418  
Fax number: 573-875-5073

**PennHIP Report**

Referring Veterinarian: Dr Heather Gavin Email: southmountainpet@hotmail.com	Clinic Name: South Mountain Pet Care Clinic Address: 132 East 13800 South Draper, UT 84020 Phone: Fax:(801) 987-3639
---	--

**Patient Information**

Client: Scribner, Jenny Patient Name: Morty Reg. Name: PennHIP Num: 187892 Species: Canine Date of Birth: 23 Dec 2021 Sex: Male Date of Study: 20 Apr 2023 Date of Report: 21 Apr 2023	Tattoo Num: Patient ID: 65440 Registration Num: Microchip Num: 985141005783441 Breed: MIXED BREED Age: 16 months Weight: 8.8 lbs/4 kgs Date Submitted: 20 Apr 2023
--	---

**Findings**

Distraction Index (DI): Right DI = 0.42, Left DI = 0.40.  
 Osteoarthritis (OA): **No radiographic evidence of OA for either hip.**  
 Cavitation/Other Findings: No cavitation present.

**Interpretation**

Distraction Index (DI): The laxity ranking is based on the hip with the greater laxity (larger DI). In this case the DI used is 0.42.  
 OA Risk Category: The DI is between 0.31 and 0.49. This patient is at mild risk for hip OA.  
 Distraction Index Chart:



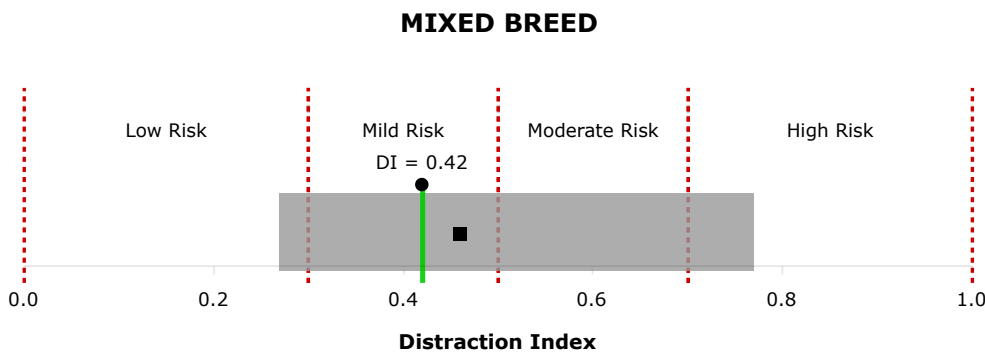

**BREED STATISTICS:** This interpretation is based on a cross-section of 12020 canine patients of the MIXED BREED breed in the AIS PennHIP database. The gray strip represents the central 90% range of DIs (0.27 - 0.77) for the breed. The breed average DI is 0.46 (solid square). The patient DI is the solid circle (0.42).

**SUMMARY:** The degree of laxity (DI = 0.42) falls within the central 90% range of DIs for the breed. This amount of hip laxity places the hip at a mild risk to develop hip OA. **No radiographic evidence of OA for either hip.**